



Case Study: Venous Stasis Ulcer



- 89 year old Caucasian female with a chronic venous stasis ulcer resulting from an unknown cause, open over three years (>1,095 days)
- Comorbidities: poor circulation in both legs
- Previous therapies include: Aquacel® AG, Calcium Alginate, Santyl® Collagenase, Medihoney™ patches, Silvercel®, and Xeroform™
- Full closure achieved with CDO at 10 ml/hr by 72 days

Time



72

1095

Prior to CDO
CDO

Day 0 – Initiation of CDO

Day 72 – Full Closure of Wound



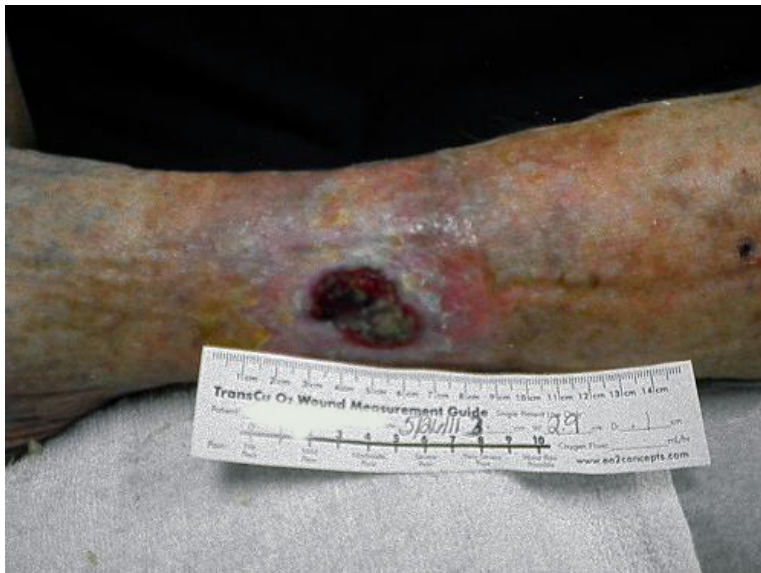

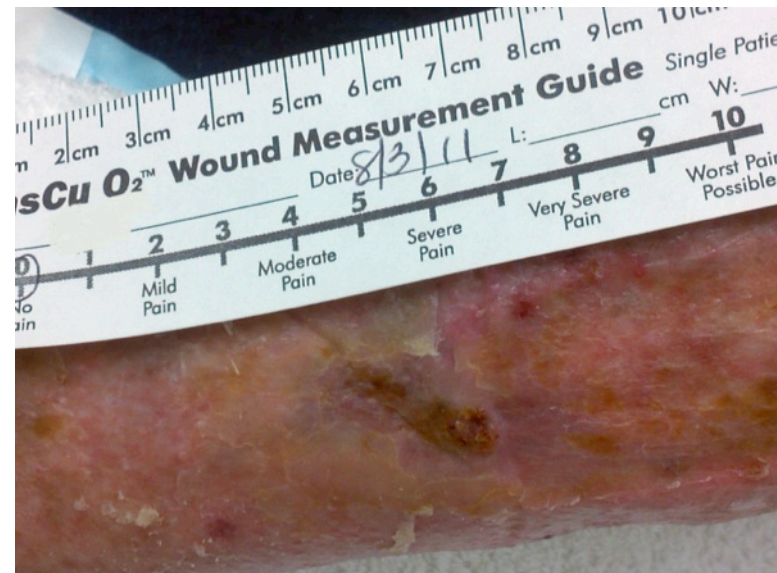

(110523GP - Pictures courtesy of Dr. Franklin Steele, MD, Valdese, North Carolina and Dawn Burk, Resp-I-Care)